Exemplos | Examples

- Exemplo 1 | Example #1

Paciente do sexo feminino, 57 anos, com quadro de dor torácica. É portadora de hipertensão arterial sistêmica e diabetes mellitus em uso de losartana e metformina. O eletrocardiograma evidencia taquicardia sinusal (FC 114 bpm) com supradesnivelamento do segmento ST de 2 mm na derivação avR, com infradesnivelamento do segmento ST de até 5 mm em D1, D2, avF, V3 a V6, o que caracteriza a **isquemia circunferencial.**

A 57-year-old female patient presenting with chest pain. She has been diagnosed with hypertension and diabetes mellitus. Currently taking losartan and metformin. The electrocardiogram showed sinus tachycardia (HR 114 bpm) with 2 mm ST-segment elevation in the avR lead, with up to 5 mm ST-segment depression in D1, D2, avF, V3 to V6, corresponding to ***circumferential ischemia.***

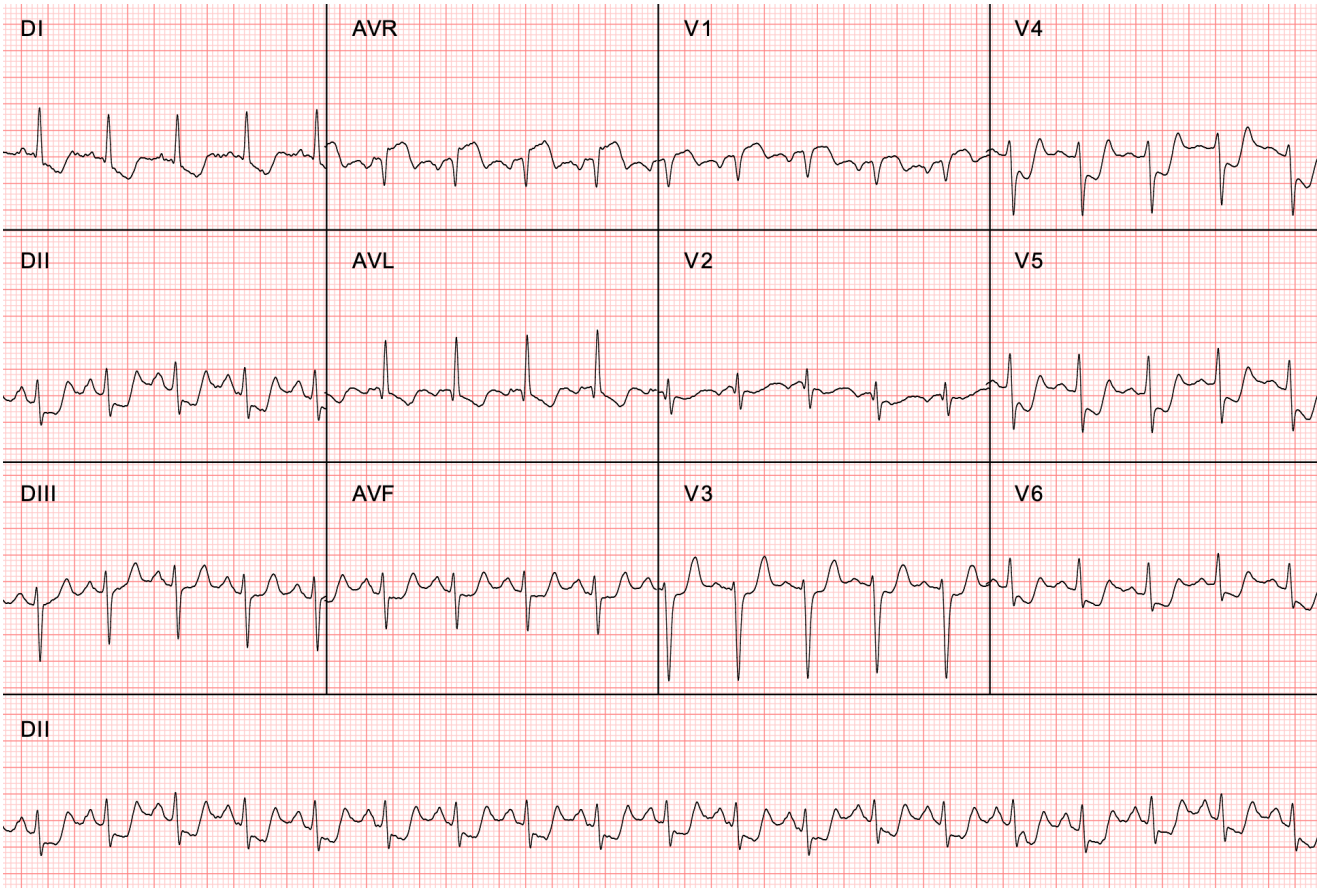

Revision #2
Created 22 May 2025 19:01:10 by Gabriela Miana
Updated 13 October 2025 13:36:35 by Gabriela Miana